The patient was then referred to our hospital for a definitive diagnosis. The test for antineutrophil cytoplasmic antibodies was negative. The patient tested positive for rheumatoid factor, although the remaining laboratory tests revealed no significant alterations. Bronchoscopy with bronchoalyeolar lavage was performed, and the bronchoalveolar lavage fluid tested negative for fungi by periodic acid-Schiff staining as well as for acid-fast bacilli by Ziehl-Neelsen staining; cultures were also negative. An open lung biopsy showed a cavitary subpleural nodule with extensive central necrosis and fibrosis with a hyaline aspect at the periphery, containing histiocytes and fibroblasts, consistent with a pulmonary rheumatoid nodule. The adjacent pulmonary tissue showed a moderate amount of interstitial mononuclear inflammatory infiltrate, with pneumocyte hyperplasia and mild interstitial fibrosis, consistent with nonspecific interstitial pneumonia. During hospitalization, the patient developed respiratory failure secondary to bacterial pneumonia, and she died in the intensive care unit.

Rheumatoid arthritis is a chronic, systemic inflammatory autoimmune disease, which is characterized by persistent inflammation of the diarthrodial joints with synovial hyperplasia that, if persistent, results in progressive joint destruction<sup>(1,2)</sup>. Approximately 40% of affected patients present extra-articular manifestations, pulmonary involvement being the second most common cause of death in such patients<sup>(1-3)</sup>.

Many recent studies published in Brazil have emphasized the importance of radiology in diagnosing thoracic diseases<sup>(4–8)</sup>. Rheumatoid nodules, usually subcutaneous, are the most common manifestation of rheumatoid arthritis. They are most common in male smokers and occur in approximately one third of HIV-infected patients. Although the nodules are typically found in periarticular areas exposed to pressure, they can also be found in other organs<sup>(3,9)</sup>. Pulmonary rheumatoid nodules are identical to the nodules found in subcutaneous tissue. They usually measure 0.5–5.0 cm in diameter, are located in peripheral areas of the upper or middle zones of the lungs, can undergo cavitation or calcification, can increase in size, and can even be spontaneously reabsorbed<sup>(1,2)</sup>. In most cases, they are asymptomatic and do not require specific treatment<sup>(3,9,10)</sup>.

Histologically, pulmonary rheumatoid nodules are similar to their extrapulmonary counterparts, with central necrosis, palisading of epithelial cells, mononuclear infiltrate, and vasculitis<sup>(2,9)</sup>. Pulmonary rheumatoid nodules should be differentiated from malignant and infectious processes, especially when there is only a solitary nodule. Therefore, radiological follow-up and occasionally a biopsy may be necessary to exclude malignancy<sup>(2,9)</sup>.

#### REFERENCES

- Yuksekkaya R, Celikyay F, Yilmaz A, et al. Pulmonary involvement in rheumatoid arthritis: multidetector computed tomography findings. Acta Radiol. 2013;54:1138–49.
- Anaya JM, Diethelm L, Ortiz LA, et al. Pulmonary involvement in rheumatoid arthritis. Semin Arthritis Rheum. 1995;24:242–54.
- 3. Sargin G, Senturk T. Multiple pulmonary rheumatoid nodules. Reumatologia. 2015;53:276–8.
- von Ranke FM, Freitas HMP, Dinoá V, et al. Congenital lobar emphysema. Radiol Bras. 2018;51:205–6.
- Oliveira DS, Araújo Filho JA, Paiva AFL, et al. Idiopathic interstitial pneumonias: review of the latest American Thoracic Society/European Respiratory Society classification. Radiol Bras. 2018;51:321–7.
- Hochhegger B, Irion KL, Hochhegger D, et al. Pneumorrhachis as a complication of bronchial asthma: computed tomography findings. Radiol Bras. 2018;51:268.
- Barbosa DL, Hochhegger B, Souza Jr AS, et al. High-resolution computed tomography findings in eight patients with hantavirus pulmonary syndrome. Radiol Bras. 2017;50:148–53.
- Belém LC, Souza CA, Souza Jr AS, et al. Metastatic pulmonary calcification: high-resolution computed tomography findings in 23 cases. Radiol Bras. 2017;50:231–6.
- 9. Amital A, Shitrit D, Adir Y. The lung in rheumatoid arthritis. Presse Med.  $2011;40(1\ Pt\ 2):e31-48.$
- Herrero HG, Sarasa MA, Marco IR, et al. Nódulos pulmonares reumatoides: forma de presentación, métodos diagnósticos y evolución, a propósito de 5 casos. Reumatol Clin. 2012;8:212–5.

## Ana Clara da Costa Geraldino<sup>1,a</sup>, Edson Marchiori<sup>1,b</sup>

1. Universidade Federal do Rio de Janeiro (UFRJ), Rio de Janeiro, RJ, Brazil. Correspondence: Dra. Ana Clara da Costa Geraldino. Rua São Clemente, 114, ap. 608, bloco 02, Botafogo. Rio de Janeiro, RJ, Brazil, 22260-002. Email: accgeraldino@gmail.com.

a. https://orcid.org/0000-0002-4812-6839; b. https://orcid.org/0000-0001-8797-7380. Received 10 October 2017. Accepted after revision 16 November 2017.

http://dx.doi.org/10.1590/0100-3984.2017.0182



## Spontaneous dissection of the left gastric artery: a rare cause of abdominal pain

Dear Editor,

A 44-year-old man was admitted to the emergency department with a 12-h history of severe epigastric pain. He reported no history of trauma or fall. Physical examination revealed a flaccid abdomen, pain on deep palpation of the epigastrium, and no signs of peritoneal irritation. The results of laboratory tests, including a complete blood count, together with the determination of the levels of amylase and transaminases, showed no relevant changes. Upper gastrointestinal endoscopy showed signs of mild non-erosive distal esophagitis and moderate erosive antral gastritis, as well as some sessile hyperplastic polyps in the gastric body. An abdominal ultrasound did not show any changes. Because of persistent pain, the patient underwent abdominal computed tomography (CT) angiography, which showed high attenuation of the tissue before contrast administration (Figure 1A). Contrast-enhanced axial CT showed diffuse irregular thickening of the left gastric artery (Figure 1B). Multiplanar reconstruction

demonstrated eccentric thickening suggestive of false lumen thrombosis (Figure 1C). Three-dimensional (3D) reconstruction revealed diffuse irregular thickening of the left gastric artery (Figure 1D). These findings are consistent with a diagnosis of spontaneous dissection of the left gastric artery. No aneurysm formations or relevant anatomical variations were found in the evaluated arteries. A multidisciplinary group recommended conservative treatment (with anticoagulant/antiplatelet therapy and analgesics), hospital discharge, and outpatient follow-up.

Spontaneous dissection of a splanchnic artery is a rare event. Although several possible causes, including fibromuscular dysplasia, congenital connective tissue disorders, cystic medial necrosis, trauma, and hypertension, have been proposed, no strong association has yet been established<sup>(1,2)</sup>. Dissection of the superior mesenteric artery has been the most often described, although its incidence is estimated at only approximately 0.06%. To our knowledge, there has been only one reported case of isolated left gastric artery dissection without aneurysm formation<sup>(3)</sup>.

Acute abdomen has been the subject of recent publications in the radiology literature of Brazil<sup>(4–8)</sup>. CT angiography is the

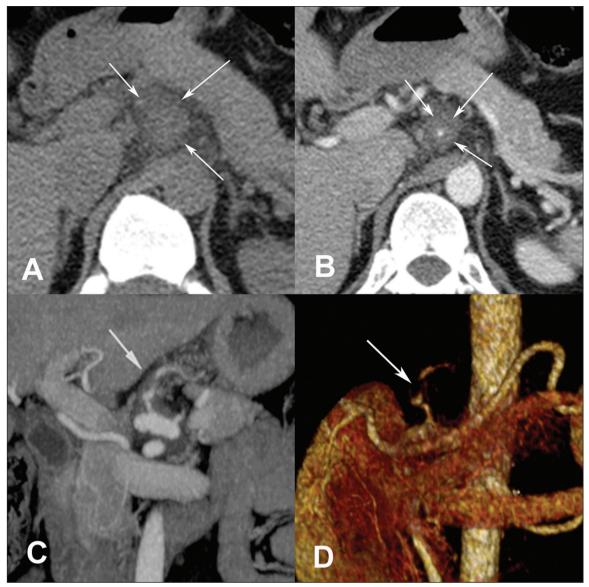

Figure 1. A: CT showing high attenuation (50 HU) of the tissue before contrast administration, consistent with hepatic thrombosis. **B:** Contrast-enhanced axial CT showing diffuse irregular thickening of the left gastric artery. **C,D:** 3D multiplanar reconstruction showing eccentric thickening suggestive of false lumen thrombosis.

modality of choice for diagnosing cases with clinical suspicion of vascular pain. It is a rapid, noninvasive method that clearly shows vascular changes and possible anatomical variations<sup>(9)</sup>. New 3D reconstruction techniques help evaluate the extent of vascular involvement and improve the definition of a morphological pattern. Although considered a pathognomonic finding of spontaneous dissection, an intimal flap is not always clearly visualized in the images. Therefore, the diagnosis of dissection in such cases depends on a finding of false lumen thrombosis or eccentric mural thrombi.

There are several available treatment approaches to spontaneous dissection of a splanchnic artery, including conservative therapy with anticoagulation and blood pressure control; percutaneous endovascular interventions such as stent placement, embolotherapy, and intralesional thrombolytic therapy; and surgical interventions such as artery ligation, endoaneurysmorrhaphy, resection by laparotomy, and aortomesenteric bypass. Conservative management with anticoagulation is recommended as the first-line therapy. Endovascular treatment is indicated in cases

of progression of the dissection, luminal thrombosis, increasing aneurysmal dilatation of the artery, or persistent symptoms despite anticoagulation. Emergency laparotomy with surgical repair should be performed in patients with suspicion of low blood flow and bowel necrosis or ruptured artery<sup>(10–13)</sup>.

## REFERENCES

- Nath A, Yewale S, Kousha M. Spontaneous isolated superior mesenteric artery dissection. Case Rep Gastroenterol. 2016;10:775–80.
- Sheldon PJ, Esther JB, Sheldon EL, et al. Spontaneous dissection of the superior mesenteric artery. Cardiovasc Intervent Radiol. 2001;24:329– 31.
- 3. Tago M, Oda Y, Furukawa NE, et al. Spontaneous dissection limited to left gastric artery. Clin Case Rep. 2017;5:1712–3.
- Miranda CLVM, Sousa CSM, Cordão NGNP, et al. Intestinal perforation: an unusual complication of barium enema. Radiol Bras. 2017;50: 339–40.
- 5. Contrera JD, Cardoso Sobrinho FT. Sliding inguinoscrotal hernia insinuating itself into the bladder, with calculi in the bladder and distal ureter. Radiol Bras. 2017;50:266–7.
- 6. Niemeyer B, Correia RS, Salata TM, et al. Subcapsular splenic hematoma

- and spontaneous hemoperitoneum in a cocaine user. Radiol Bras. 2017; 50:136-7.
- Naves AA, D'Ippolito G, Souza LRMF, et al. What radiologists should know about tomographic evaluation of acute diverticulitis of the colon. Radiol Bras. 2017;50:126–31.
- 8. Pires ACA, Oliveira DC, Nacif MS, et al. Broesike hernia: long-standing incharacteristic abdominal pain. Radiol Bras. 2018;51:338–9.
- Kwon LM, Ha HI, Kim MJ, et al. A case of spontaneous isolated dissection of left gastric artery. J Korean Med Sci. 2016;31:1349–50.
- Park UJ, Kim HT, Cho WH, et al. Clinical course and angiographic changes of spontaneous isolated superior mesenteric artery dissection after conservative treatment. Surg Today. 2014;44:2092

  –7.
- 11. Ko SH, Hye R, Frankel DA. Management of spontaneous isolated visceral artery dissection. Ann Vasc Surg. 2015;29:470–4.
- 12. Takahashi B, Nakayama Y, Shiroma S, et al. Three case reports of spontaneous isolated dissection of the superior mesenteric artery with an algorithm proposed for the management. Ann Vasc Dis. 2015;8:120–3.

 Nasser F, Affonso BB, Zurstrassen CE, et al. Sangramento espontâneo de artéria lombar em paciente com doença de Von Recklinghausen: tratamento endovascular. J Vasc Bras. 2008;7:389–92.

### Rômulo Florêncio Tristão Santos<sup>1,a</sup>, Denise Maria Rissato Camilo<sup>1,b</sup>, Thiago Alonso Domingos<sup>2,c</sup>, Thiago Franchi Nunes<sup>1,d</sup>, Edson Marchiori<sup>3,e</sup>

1. Universidade Federal de Mato Grosso do Sul (UFMS), Campo Grande, MS, Brazil. 2. Universidade Anhanguera, Campo Grande, MS, Brazil. 3. Universidade Federal do Rio de Janeiro (UFRJ), Rio de Janeiro, RJ, Brazil.

Correspondence: Dr. Edson Marchiori. Rua Thomaz Cameron, 438, Valparaiso. Petrópolis, RJ, Brazil, 25685-120. Email: edmarchiori@gmail.com.

- a. https://orcid.org/0000-0002-8679-7369; b. https://orcid.org/0000-0002-9016-8610; c. https://orcid.org/0000-0001-5158-0015; d. https://orcid.org/0000-0003-0006-3725; e. https://orcid.org/0000-0001-8797-7380.
- Received 24 October 2017. Accepted after revision 16 November 2017.

http://dx.doi.org/10.1590/0100-3984.2017.0199

(cc)) BY

# Fibroepithelial polyp of the ureter: the value of magnetic resonance imaging of the urinary tract in diagnosis and therapeutic planning

Dear Editor,

A 33-year-old woman presented with a five-month history of intermittent lumbar pain radiating to the suprapubic region. She reported no dysuria or hematuria. Computed tomography showed ureterolithiasis, and the patient was treated conservatively, which resulted in partial improvement. She evolved to worsening of the intensity and frequency of pain, together with pollakiuria. Physical examination revealed no significant alterations. A rapid urine test demonstrated erythrocytes in the urinary

sediment. Magnetic resonance imaging revealed an elongated polypoid formation, likely originating from the middle ureter, with inferior displacement, measuring approximately 4.8 cm in length (Figures 1A and 1B). Ureteroscopy showed an intraluminal ureteral polyp (Figure 1C). The patient underwent endoscopic resection (Figure 1D), which was successful, resulting in improvement of the signs and symptoms. The pathology report confirmed the presumed diagnosis of fibroepithelial polyp (FEP).

Although tumors of the genitourinary tract are not uncommon<sup>(1-4)</sup>, primary tumors of the ureter are rare, accounting for only 1% of all tumors of the upper urinary tract. Benign lesions are even rarer, accounting for only 20% of all tumors of the ureter,

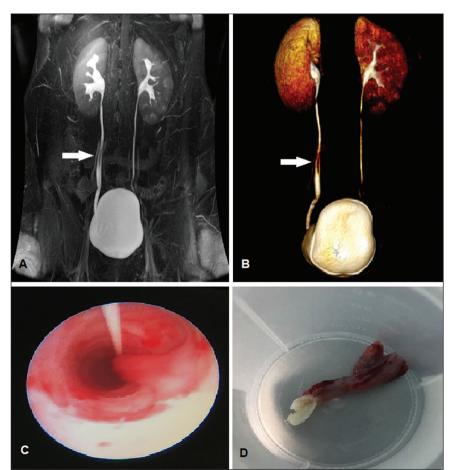

Figure 1. Coronal magnetic resonance imaging of the urinary tract (A) and three-dimensional reconstruction (B), showing an elongated polypoid formation with a probable origin in the middle ureter (arrow). C: Ureteroscopy showing an intraluminal polyp. D: Macroscopic aspect of the lesion.