

Intraventricular ganglioglioma with dissemination of cerebrospinal fluid

Dear Editor,

A 26-year-old female patient presented with complaints of a bilateral reduction in visual acuity, headache, and generalized tonic-clonic seizures. Computed tomography of the brain revealed obstructive hydrocephalus, together with an expansile lesion occupying the third ventricle and extending to the left lateral ventricle. The presence of the intraventricular lesion was confirmed by magnetic resonance imaging (MRI), with signal intensity that was intermediate in a T1-weighted sequence and high in a T2-weighted sequence, showing contrast enhancement, as well as the invasion of the fourth ventricle (Figure 1). The patient was submitted to resection of the lesion that occupied the third ventricle. The tumor was drained, facilitating the clearing of the foramen of Monro and consequent resolution of the hydrocephalus. There was bilateral improvement of the visual turbidity, although the visual deficit persisted in the left eye, without other neurological deficits. The histopathological report described glial and neuronal neoplasia with ganglion cells, consistent with World Health Organization (WHO) grade I ganglioglioma. Subsequently, the patient underwent lumbar puncture with collection of cerebrospinal fluid (CSF), which was found to contain neoplastic cells. MRI of the lumbar spine revealed an intraspinal extramedullary lesion, with high signal

intensity in a T2-weighted sequence and contrast enhancement, in contact with the posterolateral aspect of the spinal cord (Figure 2), suggestive of CSF dissemination.

A number of recent studies have emphasized the importance of MRI in assessing the central nervous system⁽¹⁻³⁾, especially in relation to brain tumors^(4,5). Gangliogliomas are rare tumors, accounting for 0.33–1.3% of all primary brain tumors⁽⁶⁾. They mainly affect children and young adults. They are considered mixed tumors because they have neuronal and glial components. These tumors are typically of low grade (WHO grade I or II), with very low rate of malignancy. The most common location of a ganglioglioma is the temporal lobe, in which case the main symptom is refractory epilepsy, although it can occur at any location within the brain or even in an extraparenchymal location, as in the case of intraventricular gangliogliomas^(6,7). On MRI, gangliogliomas can present as cystic, solid-cystic, or completely solid lesions, typically with contrast uptake. However, the absence of enhancement does not exclude the diagnosis⁽⁸⁾. Intraventricular gangliogliomas are quite rare, few cases having been reported in the literature. The symptoms of intraventricular gangliogliomas differ from those of intraparenchymal gangliogliomas, the former typically not being associated with epilepsy. The symptoms of intraventricular ganglioglioma are caused by obstruction of CSF flow and hydrocephalus, headache and visual impairment being common⁽⁸⁾. According to various reports⁽⁶⁻¹¹⁾,

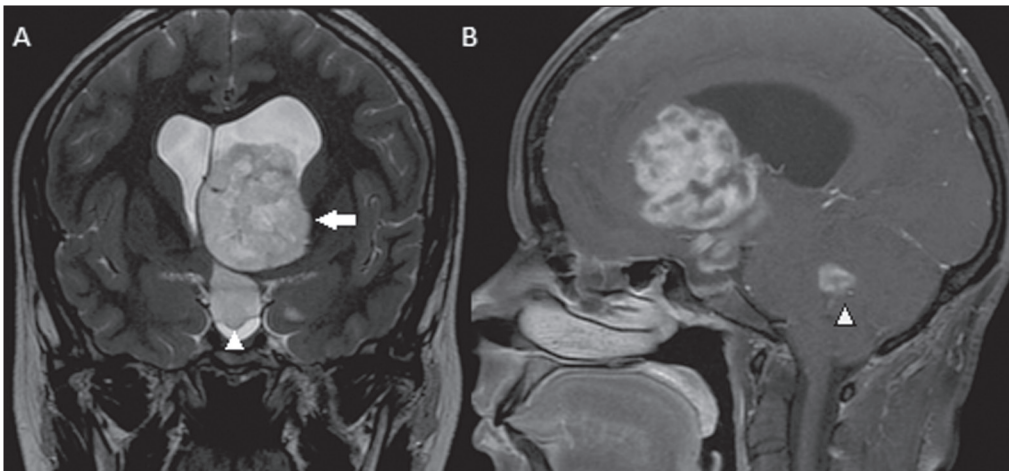

Figure 1. Coronal T2-weighted MRI sequence (A) and contrast-enhanced sagittal T1-weighted MRI sequence (B) showing a lesion with discretely elevated signal intensity on the T2-weighted sequence and heterogeneous contrast enhancement throughout the left lateral ventricle (arrow), extending through the foramen of Monro to the third ventricle (arrowhead in A). In the sagittal acquisition, the lesion can also be seen within the fourth ventricle (arrowhead in B).



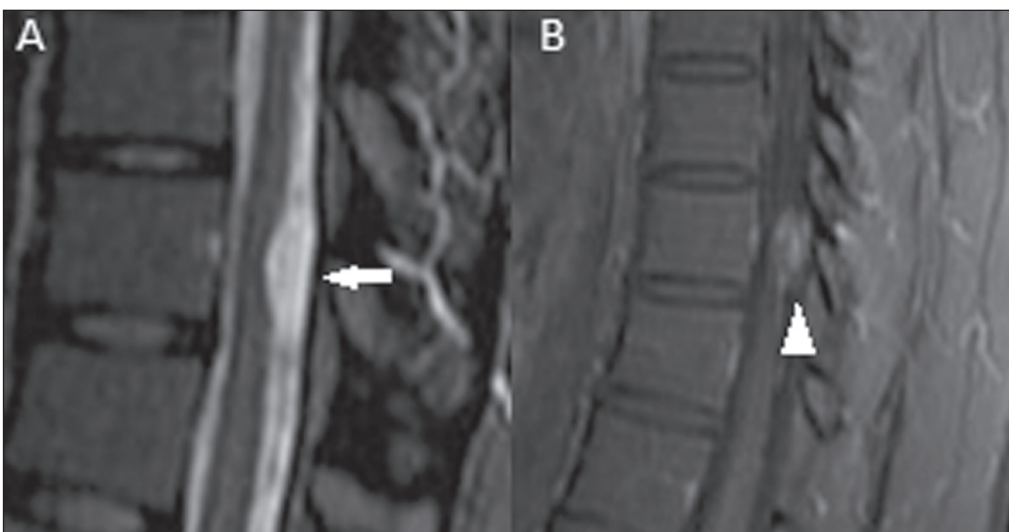

Figure 2. Sagittal T2-weighted MRI sequence (A) and contrast-enhanced sagittal T1-weighted MRI sequence (B) showing an intradural extramedullary lesion in the lower dorsal spine, with elevated signal intensity on the T2-weighted sequence (arrow) and intense contrast enhancement (arrowhead), consistent with leptomeningeal involvement.

intraventricular gangliogliomas can originate in the lateral ventricles, in the third ventricle, and fourth ventricles—some even originating in the choroid plexus—and should always be included in the differential diagnosis of intraventricular lesions.

The case presented here was one of an intraventricular ganglioglioma apparently originating in the third ventricle, extending to the lateral ventricles and the fourth ventricle, the histopathological diagnosis being WHO grade I ganglioglioma with signs of CSF dissemination during subsequent examinations. In conclusion, a diagnosis of ganglioglioma should be considered in the presence of intraventricular lesions. In addition, imaging of the neuroaxis is recommended, regardless of the histopathological grade of the lesion, because CSF dissemination has been reported in the monitoring of other low-grade tumors, including gangliogliomas^(12,13).

REFERENCES

1. Georgeto SM, Zicarelli CAM, Gariba MA, et al. T1-weighted gradient-echo imaging, with and without inversion recovery, in the identification of anatomical structures on the lateral surface of the brain. *Radiol Bras.* 2016;49:382–8.
2. Niemeyer B, Muniz BC, Gasparetto EL, et al. Congenital Zika syndrome and neuroimaging findings: what do we know so far? *Radiol Bras.* 2017;50:314–22.
3. Jugpal TS, Dixit R, Garg A, et al. Spectrum of findings on magnetic resonance imaging of the brain in patients with neurological manifestations of dengue fever. *Radiol Bras.* 2017;50:285–90.
4. Sharma R, Gupta P, Mahajan M, et al. Giant nontraumatic intradiploic arachnoid cyst in a young male. *Radiol Bras.* 2016;49:337–9.
5. Queiroz RM, Abud LG, Abud TG, et al. Burkitt-like lymphoma of the brain mimicking an intraventricular colloid cyst. *Radiol Bras.* 2017;50:413–4.
6. Deling L, Nan J, Yongji T, et al. Intraventricular ganglioglioma prognosis and hydrocephalus: the largest case series and systematic literature review. *Acta Neurochir (Wien).* 2013;155:1253–60.
7. Hauck EF, Vu L, Campbell GA, et al. Intraventricular ganglioglioma. *J Clin Neurosci.* 2008;15:1291–3.
8. Samdani AF, Torre-Healy A, Khalessi A, et al. Intraventricular ganglioglioma: a short illustrated review. *Acta Neurochir (Wien).* 2009;151:635–40.
9. Jaeger M, Hussein S, Schuhmann MU, et al. Intraventricular trigonal ganglioglioma arising from the choroid plexus. *Acta Neurochir (Wien).* 2001;143:953–5.
10. Prasad GL, Kumar R, Kurwale N, et al. Intraventricular gangliogliomas: a review. *World Neurosurg.* 2016;87:39–44.
11. Castro FD, Reis F, Guerra JGG, et al. Intraventricular mass lesions at magnetic resonance imaging: iconographic essay – part 1. *Radiol Bras.* 2014;47:176–81.
12. Jay V, Squire J, Blaser S, et al. Intracranial and spinal metastases from a ganglioglioma with unusual cytogenetic abnormalities in a patient with complex partial seizures. *Childs Nerv Syst.* 1997;13:550–5.
13. Syed HR, Rhee JW, Jha RT, et al. Concurrent intraventricular and sacral spinal drop metastasis of ganglioglioma in an adult patient: a case report and review of literature. *Cureus.* 2016;8:e538.

Patricia Pitta de Abreu¹, Bernardo Carvalho Muniz¹, Nina Ventura¹, Emerson Gasparetto¹, Edson Marchiori²

1. Instituto Estadual do Cérebro Paulo Niemeyer, Rio de Janeiro, RJ, Brazil. 2. Universidade Federal do Rio de Janeiro (UFRJ), Rio de Janeiro, RJ, Brazil. Mail- ing address: Dra. Patricia Pitta de Abreu. Instituto Estadual do Cérebro Paulo Niemeyer. Rua do Rezende, 156, Centro. Rio de Janeiro, RJ, Brazil, 20230-024. E-mail: papitta@gmail.com.

<http://dx.doi.org/10.1590/0100-3984.2016.0222>

Malformation of the brainstem accompanied by cortical dysplasia

Dear Editor,

We present the case of a 20-year-old woman referred for investigation of epilepsy. A magnetic resonance imaging (MRI) study (Figure 1) showed bilateral areas of focal cortical dysplasia (FCD) along the perisylvian cortex, together with a brainstem malformation characterized by a ventral cleft at the pons-medulla junction. Diffusion tensor imaging (DTI) revealed the absence of transverse pontine fibers and of the medial lemniscus.

Midbrain-hindbrain (MBHB) malformations include a large group of posterior fossa malformations, with different mechanisms and genetic components involved. The clinical findings are nonspecific, varying from hypotonia to seizures and lack of developmental progress⁽¹⁾. A recent classification of MBHB malformations proposed by Barkovich et al.⁽²⁾ is based mainly on embryology and genetics⁽³⁾. According to that classification system, the ventral cleft seen in our case suggests a regional (group III) developmental defect. Predominantly brainstem malformations may be better evaluated in MRI with three-dimensional, heavily T2-weighted, steady-state sequences, which allow adequate visualization of the cranial nerve in the basal cisterns. DTI of the brainstem may also be helpful and shows promise for further delineating axonal path disorders of the brainstem in the absence of obvious structural defects⁽¹⁾. Although MBHB malformations can occur in isolation, many of them are accompanied by other malformations, particularly supratentorial malformations, which tend to have a significant effect on the prognosis of these patients. Severe hypoplasia of the pons and medulla with a dorsal cleft and absence of the fascial colliculus can occur in a recently described syndrome—horizontal gaze palsy with progressive scoliosis—which is a rare autosomal recessive disease, characterized by congenital absence

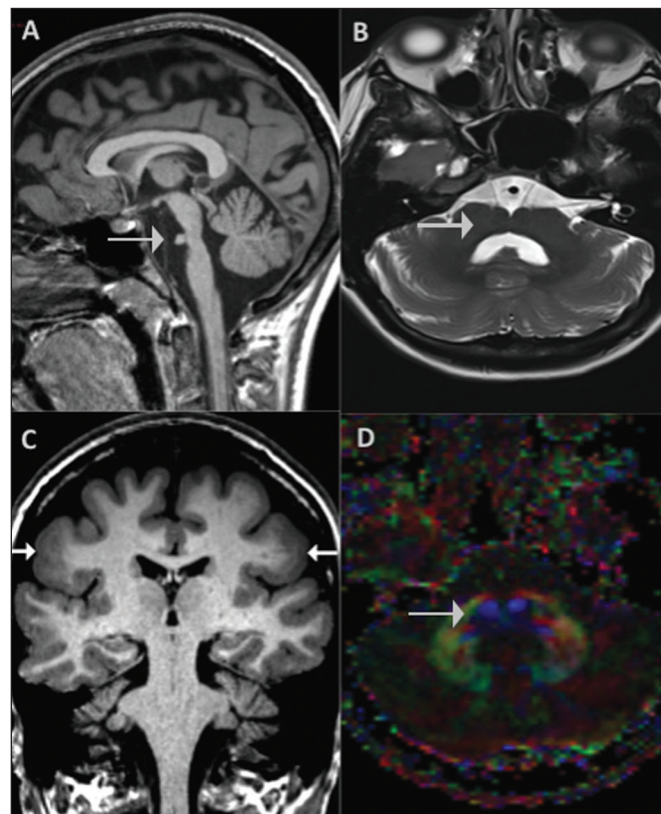

Figure 1. **A:** Sagittal T1-weighted image depicting a short pons (arrow). **B:** Axial T2-weighted image at the pons-medulla junction showing a ventral cleft (arrow). **C:** Coronal T1-weighted image showing cortical dysplasia (arrows) with a thickened cortex. **D:** Axial fractional anisotropy color map showing the absence of transverse pontine fibers and of the medial lemniscus (arrow).