Free-floating thrombus in the aortic arch

Dear Editor,

A 32-year-old female patient was admitted to the emergency room with abdominal pain, nausea, and vomiting. During the diagnostic investigation, she reported no history of comorbidities. A contrast-enhanced computed tomography (CT) scan of the abdomen demonstrated areas of low uptake, characteristic of infarcts, located in the right lobe of the liver and in the body of the pancreas, partially involving the left kidney and spleen, accompanied by luminal filling defects in the celiac trunk and its branches, as well as in the left renal artery and superior mesenteric branches, consistent with thrombi (Figures 1A, 1B and 1C). Laboratory tests revealed hypercoagulability due to protein C deficiency. The investigation was complemented with CT angiography of the thoracic aorta, which revealed low-attenuation material within the lumen, with a pedicle adhered to the distal portion of the aortic arch, on the wall opposite the origin of the subclavian artery, resulting in a filling defect, suggestive of pedunculated thrombus (Figure 1D). We considered the possibility of a free-floating thrombus in the aortic arch, complicated by systemic embolization. Surgical removal of the thrombus, with repair of the base of the lesion, was indicated. Subsequently,

histopathology confirmed the initial hypothesis of an organized thrombus, with no evidence of malignancy.

Free-floating thrombus in the aorta is defined as a nonadherent portion of a thrombus, floating within the aortic lumen. It is a rare condition, only approximately 100 cases having been described in the literature. In general, it is uncommon to find an aortic thrombus in the absence of an aneurysm or atherosclerosis⁽¹⁾. In such cases, the thrombus is often associated with hypercoagulability, trauma, malignant neoplasm, previous surgery, or turbulent blood flow.

The clinical presentations of free-floating thrombus range from asymptomatic disease to symptoms related to cerebral, peripheral, or organ embolization (1–6). However, the prevalence of embolization is higher in cases of floating thrombi than in those of adherent thrombi (75% vs. 12%). Although most cases of aortic thrombus are diagnosed after embolic events, some are diagnosed on the basis of incidental findings on routine examinations (1,5). As reported in the literature, the diagnosis has typically been confirmed through transesophageal echocardiography or CT angiography, the latter being the modality that is currently preferred (1). Among thrombi in the thoracic aorta, the most common locations are the aortic isthmus and the distal portion of the aortic arch on the side opposite the origin of the subclavian artery (4).

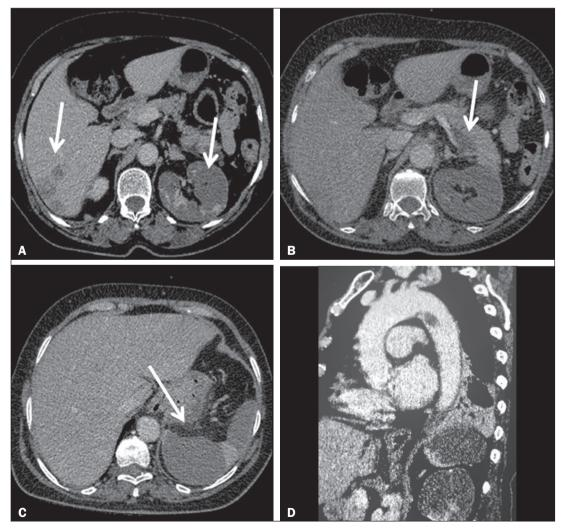

Figure 1. Contrast-enhanced axial CT of the abdomen, axial sections, showing areas of low uptake, characteristic of infarcts, located in the right lobe of the liver (**A**) and in the body of the pancreas (**B**), partially involving the left kidney (**A**) and spleen (**C**). **D:** CT angiography of the thoracic aorta showing a pedunculated thrombus adhered to the distal portion of the aortic arch, on the wall opposite the origin of the subclavian artery.

Because of the high risk of massive systemic embolization, it is considered necessary to treat a free-floating thrombus in the aortic arch. However, the ideal treatment remains undefined. Although the use of a thrombolytic is considered one of the options, it carries the risk of selective lysis of the pedicle of the lesion, which would have catastrophic results. In selected patients, surgical treatment is thought to be the most acceptable option^(2,4-6).

The purpose of this report was to describe a rare case of floating thrombus in the aortic arch with systemic embolization. In the case reported here, the thrombus was treated successfully through surgery.

REFERENCES

- Kim SD, Hwang JK, Lee JH, et al. Free floating thrombus of the aorta: an unusual cause of peripheral embolization. J Korean Surg Soc. 2011; 80:204–11.
- Fischer ML, Matt P, Kaufmann BA, et al. An unusual cause of thromboembolic disease. Cardiovascular Medicine. 2015;18:229–30.

- Rancic Z, Pfammatter T, Lachat M, et al. Floating aortic arch thrombus involving the supraaortic trunks: successful treatment with supraaortic debranching and antegrade endograft implantation. J Vasc Surg. 2009;50:1177–80.
- Noh TO, Seo PW. Floating thrombus in aortic arch. Korean J Thorac Cardiovasc Surg. 2013;46:464–6.
- John SH, Kim NH, Lim JH, et al. Floating thrombus in the aortic arch: a case report. Korean Circulation J. 2005;35:180–2.
- Choi JB, Choi SH, Kim NH, et al. Floating thrombus in the proximal aortic arch. Tex Heart Inst J. 2004;31:432

 –4.

Marcelo Coelho Avelino¹, Carla Lorena Vasques Mendes de Miranda², Camila Soares Moreira de Sousa², Breno Braga Bastos³, Rafael Soares Moreira de Sousa⁴

1. Hospital de Urgência de Teresina Prof. Zenon Rocha, Teresina, Pl, Brazil. 2. Med Imagem, Teresina, Pl, Brazil. 3. UDI 24 horas, Teresina, Pl, Brazil. 4. Hospital Antônio Prudente, Fortaleza, CE, Brazil. Mailing address: Dra. Camila Soares Moreira de Sousa. Med Imagem – Setor de Radiologia. Rua Paissandu, 1862, Centro. Teresina, Pl, Brazil, 64001-120. E-mail: camilasoares_@hotmail.com.

http://dx.doi.org/10.1590/0100-3984.2016.0083

Fistula between the abdominal aorta and a retroaortic left renal vein: a rare complication of abdominal aortic aneurysm

Dear Editor.

A 63-year-old man was referred to our hospital with abdominal pain, left varicocele, hematuria, and acute kidney injury. Multislice computed tomography (CT) revealed a 7.8 cm infrarenal abdominal aortic aneurysm and no contrast enhancement of the left kidney (Figure 1A), as well as a retroaortic left renal vein and dilatation of the left gonadic vein (Figure 1B), together with simultaneous contrast enhancement of the aneurysm, inferior vena cava, and left renal vein, suggesting the

presence of a fistula between the abdominal aortic aneurysm and the aberrant left renal vein (Figures 1C and 1D). Given the suitability of the aneurysm, we decided to perform endovascular repair. Exclusion of the aneurysm and the aorto-left renal vein fistula was achieved after successful deployment of a $26{-}14 \times 165$ mm bifurcated endoprosthesis with a $16{-}16 \times 95$ contralateral limb (Gore Excluder; W.L. Gore and Associates, Flagstaff, AZ, USA). After endovascular management, renal function initially improved. The patient presented intraoperative hypotension, and the postoperative course was complicated by brain ischemia. Unfortunately, the patient died 65 days after surgery due to multiorgan failure.

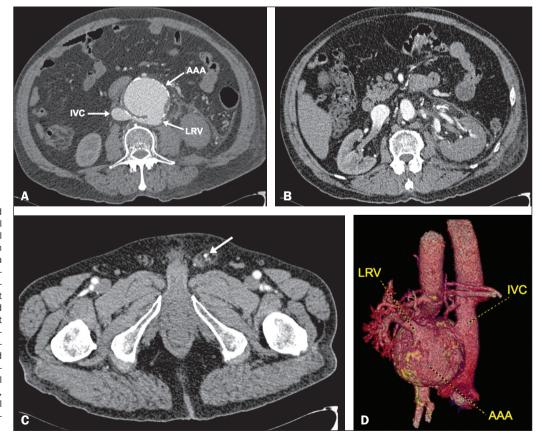

Figure 1. A-C: Contrast-enhanced axial CT slices showing equal opacification of the infrarenal aorta, a retroaortic left renal vein (LRV), and the inferior vena cava (IVC), confirming the fistula between an abdominal aortic aneurism (AAA) and the aberrant left renal vein (A). Note the reduced contrast enhancement of the left kidney (B) with dilatation and arterial enhancement of the left gonadic vein (arrow, C), accompanied by left varicocele. D: Contrast-enhanced CT, with three-dimensional reconstruction, in a posterior view, showing the retroaortic left renal vein in communication with the abdominal aortic aneurysm.